



PATIENT PRESENTING CLINICAL SIGNS

PATIENT Bailey Materi History: Progressive diarrhea over one year with no response to diet and probiotics. No weight loss.

SPECIES Physical Examination: N/A.

Feline Urinalysis: N/A.

BREED CBC: Normal.

DSH Serum Biochemistry: Normal.

Radiographic Findings: N/A.

SEX

MN

ULTRASONOGRAPHIC EXAMINATION OF THE ABDOMEN

AGE *Urinary System*

9 years Full urinary bladder with a normal thickness and appearance of the wall. Normal anechoic urine with no sediment or uroliths evident.

WEIGHT Normal trigone area, proximal urethra, and iliac blood vessels.

8 kg Normal iliac lymph nodes. Ureters not visualized.

INTERPRETED BY Normal renal size (left 4.2 cm, right 4.5 cm), echogenic appearance, cortico-medullary differentiation, pelvis, and capsule.

Remo Lobetti, BVSc,
MMedVet (Med), PhD,
Dipl. ECVIM

Reproductive System

N/A.

IMAGING PERFORMED BY

Adrenal Glands

Dr Goeres Normal position, shape, echogenic, and size. Left 0.47 cm.

HOSPITAL NAME

Spleen

Kelowna Veterinary Hospital Normal size and echogenic appearance. Smooth homogenous parenchyma, regular curvilinear capsule, and normal vasculature. No evidence of inflammatory, neoplastic, infarction, or infiltrative changes noted.

REFERRING VET

Liver

Dr Goeres Normal size, echogenic appearance, portal markings, and regular curvilinear capsule. No nodules or masses evident. Full gall bladder containing normal anechoic bile. Normal appearance and thickness of the gall bladder wall. Normal bile duct.

INVOICE

303988

DATE

3/9/23



PATIENT *Gastrointestinal*

Bailey Materi

SPECIES

Feline

BREED

Pancreas

DSH

Normal size and echogenic appearance. Normal echogenic appearance of the mesentery and fat surrounding the pancreas.

SEX

Free Abdomen

MN

No mesenteric lymphadenomegaly.

AGE

No ascites evident.

9 years

ULTRASONOGRAPHIC FINDINGS

WEIGHT

Primary Findings:

8 kg

- Enteropathy.

INTERPRETED BY

Secondary Findings:

Remo Lobetti, BVSc,
MMedVet (Med), PhD,
Dipl. ECVIM

- None.

INTERPRETATION OF THE FINDINGS & FURTHER RECOMMENDATIONS

IMAGING PERFORMED BY

Etiologies for the enteropathy would be inflammatory bowel disease, parasitic enteritis, granulomatous enteritis, and dietary hypersensitivity (unless been on an exclusive hypoallergic/novel protein diet); with lymphoma a less likely differential diagnosis.

Dr Goeres

HOSPITAL NAME

Further assessment would fecal analysis, cobalamin assay, and endoscopy of both the upper and lower GI tract with biopsies.

Kelowna Veterinary
Hospital

REFERRING VET

Specific therapy would be dependent on an etiological diagnosis. Symptomatic management would be hypoallergic/novel protein diet, course of fenbendazole, cobalamin supplementation, and possibly prednisolone.

Dr Goeres

INVOICE

303988

DATE

3/9/23



PATIENT IMAGES

Bailey Materi **Liver**

SPECIES

Feline

BREED

DSH

SEX

MN

AGE

9 years

WEIGHT

8 kg

Urinary bladder



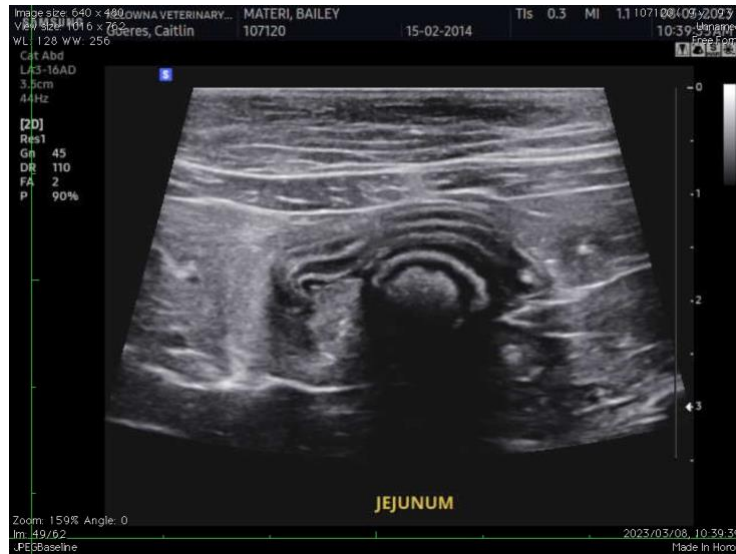

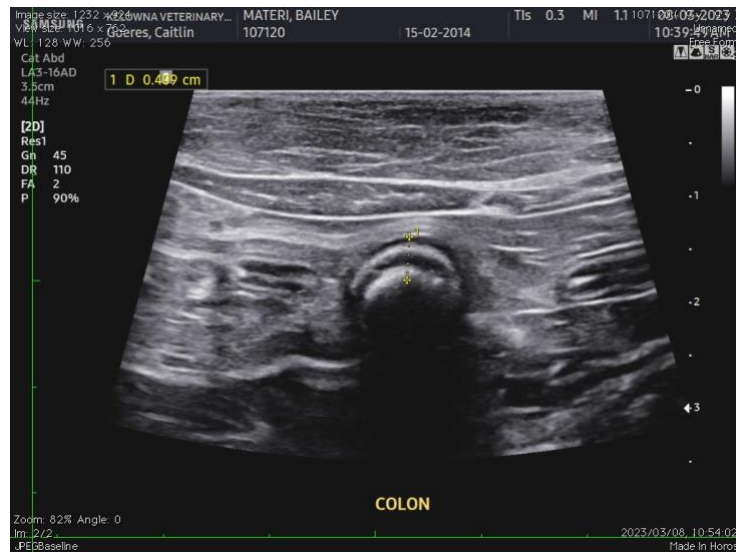

INTERPRETED BY

Remo Lobetti, BVSc,
MMedVet (Med), PhD,
Dipl. ECVIM

IMAGING PERFORMED BY

Dr Goeres

HOSPITAL NAME

Kelowna Veterinary
Hospital

REFERRING VET

Dr Goeres

INVOICE

303988

DATE

3/9/23

The information and recommendations provided are based on the images presented by the referring veterinarian. No evaluation can be communicated regarding pathology that was not visible in the image/video clips provided.

Thank you for this referral. If the clinical or image interpretation does not parallel your findings or if I can be of any further assistance, please contact me.

Remo Lobetti, BVSc, MMedVet (Med), PhD, Dipl. ECVIM (Internal Medicine)
rlobetti@mweb.co.za